

3. Ovadia S, Lyssy L, Zubkov T. Pericardial Effusion as an Expression of Thyrotoxicosis. *Tex Heart Inst J* 2007;**34**(1):88-90.
4. Nakata A, Komiya R, Ieki Y, Yoshizawa H, Hirota S, Takazakura E. A patient with Graves' disease accompanied by bloody pericardial effusion. *Internal Medicine* 2005;**44**(10):1064-1068.

PATCHY SMALL BOWEL ISCHAEMIA SECONDARY TO SEPSIS

Editor,

Insufficient blood perfusion to the small bowel may result from arterial occlusion by embolus or thrombosis, thrombosis of the venous system, or non-occlusive processes such as vasospasm or low cardiac output. Patterns of segmental, skipped, or patchy small bowel ischaemia have been reported post abdominal aortic aneurysm repair and is thought to imply that microembolisation has played an important role¹. Microvascular thrombi in various organs can result from disseminated intravascular coagulation². We present a case of patchy small bowel ischaemia in a septic patient who had developed evidence of disseminated intravascular coagulation.

Case presentation: A 50-year-old man prescribed four weeks of diclofenac for a muscular strain presented with frank haematemesis secondary to an eroding gastric ulcer measuring 7 cm in diameter. A partial gastrectomy and Roux-en-Y reconstruction was performed and a massive blood transfusion of 25 units was required peri-operatively. The patient was referred to a tertiary care centre for intensive care where on day six post operatively, he developed peritonitis as a result of a biliary leak from his duodenal stump. His blood tests at that time were suggestive of non-overt disseminated intravascular coagulation secondary to sepsis with an elevated D-dimer of 7.36 µg/ml (0.01-0.5 µg/ml). An emergency exploratory laparotomy was performed. This revealed a duodenal stump blowout and a 2 inch segment of proximal jejunum containing multiple less than 1 cm blisters in a triangular arrangement (figure 1). These were found to be necrotic areas and were resected. Histology of the specimen confirmed areas of transmural haemorrhagic ischaemic necrosis associated with a marked serosal exudate and incipient perforation. Thrombi were histologically identified within the omentum. Later in the post-operative period he developed bleeding from his duodenal stump for which he had successful radio-embolisation of the gastroduodenal artery. After a complicated postoperative period, he was discharged

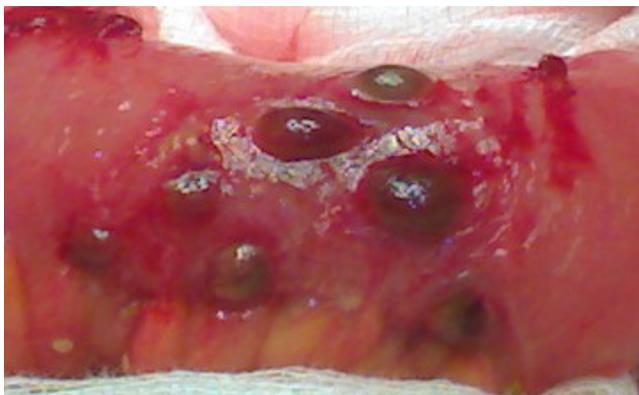

Fig 1. Proximal jejunum with multiple necrotic areas

home. Although, patchy bowel ischaemia has been reported in past, this pattern in a mid jejunal small bowel segment containing multiple less than 1 cm areas of necrosis in a septic patient has not been reported to our knowledge.

Discussion: Patchy small bowel ischaemia has been noted in patients following abdominal aortic aneurysm repair¹. Some of these patients have been found to have widespread microembolisation or to have pathological evidence of microemboli. As a result it has been postulated that this pattern of ischaemia is a direct consequence of microembolisation³. Sepsis almost invariably leads to haemostatic abnormalities. These range from the insignificant to severe disseminated intravascular coagulation. Compelling evidence from clinical and experimental studies suggests that disseminated intravascular coagulation is involved in the pathogenesis of microvascular dysfunction and that deposition of microvascular thrombi can occur^{3,4}. Given the above patient had an elevated D-dimer and evidence of thrombi on histology it is our feeling that the likely mechanism behind this unusual intra-operative finding was microembolisation. With sepsis related disseminated intravascular coagulation being the most likely cause.

Conclusions: We conclude that in septic patients, the bowel should be carefully examined as missing such pathology will have serious implications for critically ill surgical patients.

The authors have no conflict of interest

*Stephen O'Neill, *F2 General Surgery*,

Arshad Malik, *SpR General Surgery*

Department of Surgery, Belfast City Hospital Trust, Belfast BT9 7AB, United Kingdom.

stephenoneill@doctors.org.uk

REFERENCES:

1. Zhang W, Kulaylat M, Anain P, Dosluoglu H, Harris L, Cherr G *et al*: Embolization as cause of bowel ischemia after endovascular abdominal aortic aneurysm repair. *J Vasc Surg* 2004;**40**(5):867-872.
2. Baglin T: Disseminated intravascular coagulation: diagnosis and treatment. *BMJ* 1996;**312**(7032):683-7
3. Dadian N, Ohki T, Veith FJ, Edelman M, Mehta M, Lipsitz EC *et al*: Overt colon ischemia after endovascular aneurysm repair: the importance of microembolization as an etiology. *J Vasc Surg* 2001;**34**(6):986-96.
4. Levi M, de Jonge E, van der Poll T. Sepsis and disseminated intravascular coagulation. *J Thromb Thrombolysis* 2003;**16**(1-2):43-7.

CLINICAL EXPERIENCE WITH INTRAVENOUS IMMUNOGLOBULIN AND TNF-A INHIBITOR THERAPIES FOR RECURRENT PREGNANCY LOSS

Editor,

We report on a 22 year-old non-smoking nulligravida who presented with her husband for in vitro fertilisation (IVF). She was in good general health and had five prior unsuccessful IVF treatments, all with implantation failure. While her TSH and T4 were normal, a strongly positive (1:25,600) thyroid peroxidase antibody (ATA) titre was noted. Their sixth IVF cycle included IVIG infusion x3 as had been used in the immediately preceding cycle. However, etanercept (Enbrel®;