

Neurology

# Unsteady gait

R Nandhagopal, S G Krishnamoorthy

Answers on p e8

An 11 year old boy presented with progressive unsteadiness of walking, dysarthria, and recurrent respiratory tract infections of eight years' duration. He was born of full term normal delivery to consanguineous parents. There was no family history of ataxia. Neurologically, he had truncal and gait ataxia, dysarthria, gaze evoked nystagmus, and abnormal ocular saccades (rapid eye movements) and smooth pursuit (tracking eye movement).

He had no sensory impairment. Deep tendon reflexes were normal. When asked to look to either side (gaze shifts), he would initially turn his head towards the target with the eyes moving in the direction opposite to the head movement (see video available on line <http://www.postgradmedj.com>). The eyes would then reach the target by performing saccadic and slow movements. Frequent eye blinking was also observed during the gaze shifts. He had no evidence

of infection at the time of evaluation. Figure 1 shows an ocular finding of diagnostic significance.

## QUESTIONS

- What is the ocular finding depicted in figure 1?
- What is the clinical diagnosis?
- What investigations would you consider?
- How would you follow up this patient?

*Postgrad Med J* 2006;**82**:e7  
(<http://www.postgradmedj.com/cgi/content/full/82/967/e7>)  
doi: 10.1136/pgmj.2005.040774



The video clip is available on line <http://www.postgradmedj.com/supplemental>

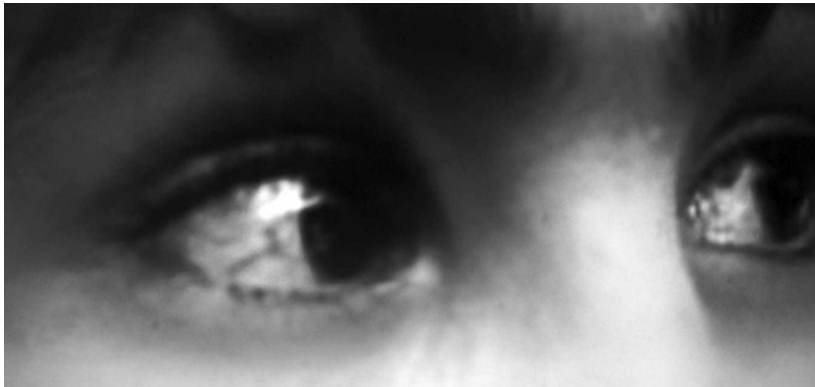

Figure 1 Clinical photograph of eyes.

## Authors' affiliations

R Nandhagopal, S G Krishnamoorthy,  
Department of Neurology, Sri Venkateswara  
Institute of Medical Sciences, Tirupati, Andhra  
Pradesh, India

Correspondence to: Dr R Nandhagopal,  
Department of Neurology, Sri Venkateswara  
Institute of Medical Sciences, Tirupati 517 507,  
Andhra Pradesh, India; [mandagopal@yahoo.com](mailto:mandagopal@yahoo.com)

Submitted 23 August 2005

Accepted 20 September 2005

Funding: none.

Competing interests: none declared.

Consent has been obtained for figure 1 and the video.